

ALERTA BIBLIOGRÁFICA y NOTICIAS

Respuesta rápida para casos de
epidemias/pandemias/desastres
naturales

Servicio Especial de la
Biblioteca Médica Nacional

No.49 / 9 junio 2020



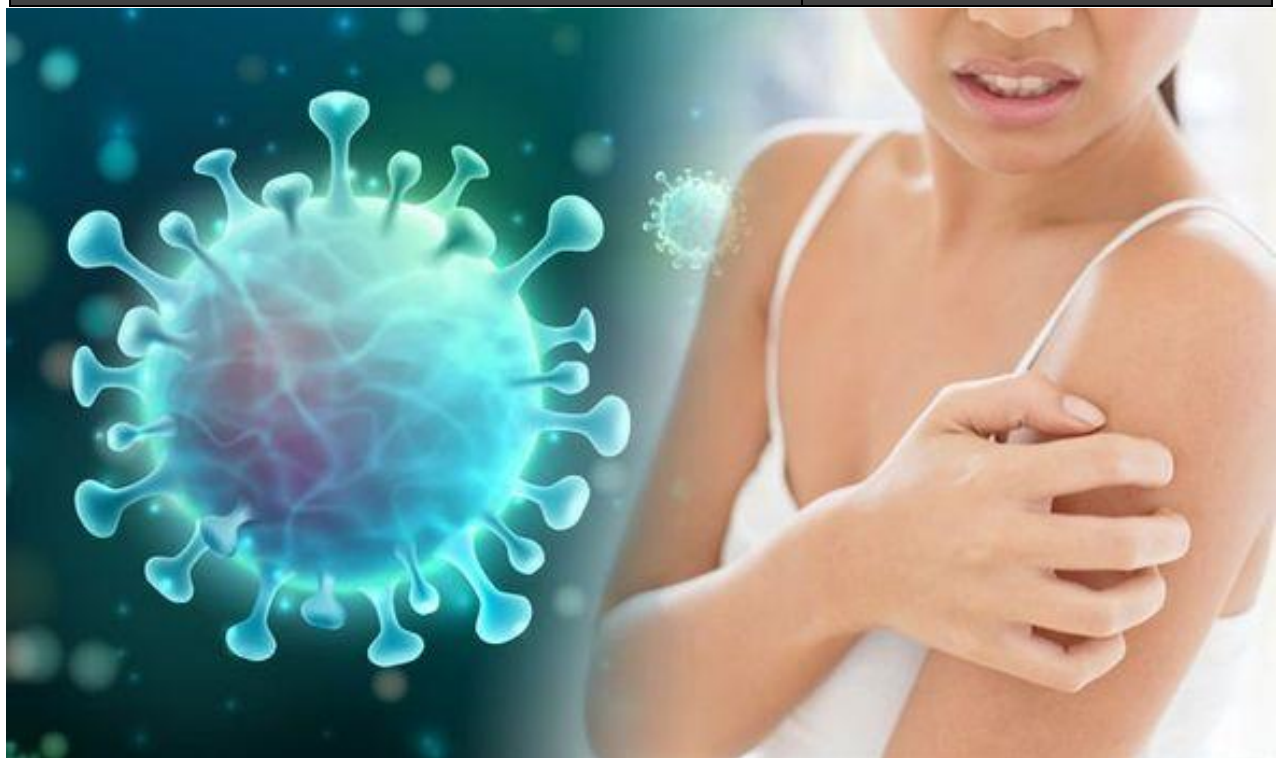

La COVID-19 y manifestaciones cutáneas

Descriptores

DeCS:

Infecciones por Coronavirus

Manifestaciones Cutáneas

Dermatología

MeSH:

Coronavirus Infections

Skin Manifestations

Dermatology

Bibliografía

1. **Acute acro ischemia in the child at the time of COVID-19.** International Federation of Podiatrists. [Internet]. 2020 [citado 9 jun 2020];20:[aprox. 10 p.]. Disponible en: <https://www.fip-ifp.org/wp-content/uploads/2020/04/acroischemia-ENG.pdf>
2. Amatore F, Macagno N, Mailhe M. **SARS-CoV-2 infection presenting as a febrile rash.** [Internet]. 2020 [citado 9 jun 2020];20:[aprox. 8 p.]. Disponible en: <https://doi.org/10.1111/jdv.16528>
<https://onlinelibrary.wiley.com/doi/epdf/10.1111/jdv.16528>
3. Atzori L, Mugheddu C, Addis G. **Psoriasis health care in the time of the coronavirus pandemic: insights from dedicated centers in Sardinia (Italy).** [Internet]. 2020 [citado 9 jun 2020];20:[aprox. 9 p.]. Disponible en: <https://doi.org/10.1111/jdv.16473>
<https://onlinelibrary.wiley.com/doi/epdf/10.1111/jdv.16473>
4. Balestri R, Rech G, Girardelli CR. **SARS-CoV-2 infection in a psoriatic patient treated with IL-17 inhibitor.** [Internet]. 2020 [citado 9 jun 2020];20:[aprox. 9 p.]. Disponible en: <https://doi.org/10.1111/jdv.16571>
<https://onlinelibrary.wiley.com/doi/epdf/10.1111/jdv.16571>
5. Balestri R, Rech G, Girardelli CR. **Occurrence of SARS-CoV-2 during mycophenolate mofetil treatment for pemphigus.** [Internet]. 2020 [citado 9 jun 2020];20:[aprox. 10 p.]. Disponible en: <https://doi.org/10.1111/jdv.16578>
<https://onlinelibrary.wiley.com/doi/epdf/10.1111/jdv.16578>
6. Beiu C, Mihai M, Popa L, et al. **Frequent Hand Washing for COVID-19 Prevention Can Cause Hand Dermatitis: Management Tips.** Cureus. [Internet]. 2020 [citado 9 jun 2020];20:[aprox. 7 p.]. Disponible en: <https://www.cureus.com/articles/29917-frequent-hand-washing-for-COVID-19-prevention-can-cause-hand-dermatitis-management-tips>
7. Benhadou F, del Marmol V. **Improvement of SARS-CoV-2 symptoms following Guselkumab injection in a psoriatic patient.** [Internet]. 2020 [citado 9 jun 2020];20:[aprox. 10 p.]. Disponible en: <https://doi.org/10.1111/jdv.16590>
<https://onlinelibrary.wiley.com/doi/epdf/10.1111/jdv.16590>
8. Campanati V, Brisigotti F. **Active implications for dermatologists in “SARS-CoV-2 era”: Personal experience and review of literature.** [Internet]. 2020 [citado 9 jun 2020];20:[aprox. 8 p.]. Disponible en: <https://doi.org/10.1111/jdv.16646>
<https://onlinelibrary.wiley.com/doi/epdf/10.1111/jdv.16646>

9. Campbell V, Middleton D, Donnelly D. **Localized mid-face miliaria as a consequence of filtering face piece respirator use during the COVID-19 pandemic.** [Internet]. 2020 [citado 9 jun 2020];20:[aprox. 9 p.]. Disponible en: <https://doi.org/10.1111/jdv.16624>
<https://onlinelibrary.wiley.com/doi/epdf/10.1111/jdv.16624>
10. Caroppo F, Biolo G, Belloni A. **SARS-CoV-2 asymptomatic infection in a patient under treatment with dupilumab.** [Internet]. 2020 [citado 9 jun 2020];20:[aprox. 7 p.]. Disponible en: <https://doi.org/10.1111/jdv.16619>
<https://onlinelibrary.wiley.com/doi/epdf/10.1111/jdv.16619>
11. Castelnovo L, Capelli F, Tamburello A. **Symmetric cutaneous vasculitis in COVID-19 pneumonia.** [Internet]. 2020 [citado 9 jun 2020];20:[aprox. 10 p.]. Disponible en: <https://doi.org/10.1111/jdv.16589>
<https://onlinelibrary.wiley.com/doi/epdf/10.1111/jdv.16589>
12. Català G, Hernández C. **Classification of the cutaneous manifestations of COVID-19: a rapid prospective nationwide consensus study in Spain with 375 cases.** [Internet]. 2020 [citado 9 jun 2020];20:[aprox. 8 p.]. Disponible en: <https://doi.org/10.1111/bjd.19163>
<https://onlinelibrary.wiley.com/doi/pdf/10.1111/bjd.19163&hl=es&sa=T&oi=ucasa&ct=ufr&ei=IMfaXrWBHI-Hy9YPv9KfsAU&scisig=AAGBfm1bdrC6oi3jI0YeEZJf93mKctNoDQ>
13. Conti C, Lasagni L, Bigi. **Evolution of COVID-19 infection in 4 psoriatic patients treated with biological drugs.** [Internet]. 2020 [citado 9 jun 2020];20:[aprox. 9 p.]. Disponible en: <https://doi.org/10.1111/jdv.16587>
<https://onlinelibrary.wiley.com/doi/epdf/10.1111/jdv.16587>
14. Darlensk Ri, Tsankov N. **COVID-19 pandemic and the skin: what should dermatologists know?** [Internet]. 2020 [citado 9 jun 2020];20:[aprox. 8 p.]. Disponible en: <https://www.ncbi.nlm.nih.gov/pmc/articles/PMC7102542/pdf/main.pdf>
15. Delfino M, Guida M, Patrì A. **SARS-CoV-2 possible contamination of genital area: implications for sexual and vertical transmission routes.** [Internet]. 2020 [citado 9 jun 2020];20:[aprox. 6 p.]. Disponible en: <https://doi.org/10.1111/jdv.16591>
<https://onlinelibrary.wiley.com/doi/epdf/10.1111/jdv.16591>
16. Dong L, Yang L, Li Y, et al. **Efficacy of hydrogel patches in preventing facial skin damage caused by mask compression in fighting against coronavirus disease-2019: a short-term, self-controlled study.** [Internet]. 2020 [citado 9 jun 2020];20:[aprox. 8 p.]. Disponible en: <https://doi.org/10.1111/jdv.16638>
<https://onlinelibrary.wiley.com/doi/epdf/10.1111/jdv.16638>

17. Duong TA, Velter C, Rybojad M. **Did Whatsapp® reveal a new cutaneous COVID-19 manifestation?** [Internet]. 2020 [citado 9 jun 2020];20:[aprox. 9 p.]. Disponible en: <https://doi.org/10.1111/jdv.16534>
<https://onlinelibrary.wiley.com/doi/epdf/10.1111/jdv.16534>
18. Estébanez A, Pérez-Santiago L, Silva E, et al. **Cutaneous manifestations in COVID-19: a new contribution.** J Eur Acad Dermatol Venereol. [Internet]. 2020 [citado 9 jun 2020];20:[aprox. 10 p.]. Disponible en: <http://doi.wiley.com/10.1111/jdv.16474>
<https://onlinelibrary.wiley.com/doi/epdf/10.1111/jdv.16474>
19. Fernández-Nieto D, Ortega-Quijano D, Segurado-Miravalles G, et al. **Comment on: Cutaneous manifestations in COVID-19: a first perspective. Safety concerns of clinical images and skin biopsies.** J Eur Acad Dermatol Venereol [Internet]. 2020 [citado 9 jun 2020];20:[aprox. 7 p.]. Disponible en: <http://doi.wiley.com/10.1111/jdv.16470>
<https://onlinelibrary.wiley.com/doi/epdf/10.1111/jdv.16470>
20. Ferrucci S, Romagnuolo M, Angileri L. **Safety of dupilumab in severe atopic dermatitis and infection of Covid-19: two case reports.** [Internet]. 2020 [citado 9 jun 2020];20:[aprox. 9 p.]. Disponible en: <https://doi.org/10.1111/jdv.16527>
<https://onlinelibrary.wiley.com/doi/epdf/10.1111/jdv.16527>
21. García-Lozano JA, Cuellar-Barboza A, Garza-Rodríguez V. **Dermatologic surgery training during the COVID-19 era.** [Internet]. 2020 [citado 9 jun 2020];20:[aprox. 8 p.]. Disponible en: <https://doi.org/10.1111/jdv.16621>
<https://onlinelibrary.wiley.com/doi/epdf/10.1111/jdv.16621>
22. Gisondi P, Piaserico S, Conti A. **Dermatologists and SARS-CoV-2: The impact of the pandemic on daily practice.** [Internet]. 2020 [citado 9 jun 2020];20:[aprox. 7 p.]. Disponible en: <https://doi.org/10.1111/jdv.16515>
<https://onlinelibrary.wiley.com/doi/epdf/10.1111/jdv.16515>
23. Goldust M, Abdelmaksoud A, Navarini AA. **Hand disinfection in the combat against Covid-19.** [Internet]. 2020 [citado 9 jun 2020];20:[aprox. 9 p.]. Disponible en: <https://doi.org/10.1111/jdv.16574>
<https://onlinelibrary.wiley.com/doi/epdf/10.1111/jdv.16574>
24. Gunawan C, Angela A, Widysanto A. **Urticarial eruption in coronavirus disease 2019 infection: a case report in Tangerang, Indonesia.** [Internet]. 2020 [citado 9 jun 2020];20:[aprox. 6 p.]. Disponible en: <https://doi.org/10.1111/jdv.16622>
<https://onlinelibrary.wiley.com/doi/epdf/10.1111/jdv.16622>

25. Hassan D, Saed H, El-Samongy MA. **COVID-19 and Dermatology: A Comprehensive Guide for Dermatologists.** [Internet]. 2020 [citado 9 jun 2020];20:[aprox. 7 p.]. Disponible en:
<https://doi.org/10.1111/jdv.16545>
<https://onlinelibrary.wiley.com/doi/epdf/10.1111/jdv.16545>
26. Hedou M, Carsuzaa F, Chary E. **Comment on “Cutaneous manifestations in COVID-19: a first perspective ” Recalcati S.** [Internet]. 2020 [citado 9 jun 2020];20:[aprox. 9 p.]. Disponible en:
<https://doi.org/10.1111/jdv.16519>
<https://onlinelibrary.wiley.com/doi/epdf/10.1111/jdv.16519>
27. Henry D, Ackerman M, Sancelme E, et al. **Urticarial eruption in COVID-19infection.** J Eur Acad Dermatol Venereol. [Internet]. 2020 [citado 9 jun 2020];20:[aprox. 5 p.]. Disponible en:
<http://doi.wiley.com/10.1111/jdv.16472>
<https://onlinelibrary.wiley.com/doi/epdf/10.1111/jdv.16472>
28. Herrero-Moyano M, Capusan TM, Andreu-Barasoain M. **A clinicopathological study of 8 patients with COVID-19 pneumonia and a late-onset exanthema.** [Internet]. 2020 [citado 9 jun 2020];20:[aprox. 5 p.]. Disponible en: <https://doi.org/10.1111/jdv.16631>
<https://onlinelibrary.wiley.com/doi/epdf/10.1111/jdv.16631>
29. Hooshang A, Nasimi M, Bigdelo Z. **Pityriasis rosea as a cutaneous manifestation of COVID-19 infection.** [Internet]. 2020 [citado 9 jun 2020];20:[aprox. 8 p.]. Disponible en:
<https://doi.org/10.1111/jdv.16579>
<https://onlinelibrary.wiley.com/doi/epdf/10.1111/jdv.16579>
30. Janah H, Zinebi A, Ibenaye J. **Atypical erythema multiforme palmar plaques lesions due to Sars-Cov-2.** [Internet]. 2020 [citado 9 jun 2020];20:[aprox. 9 p.]. Disponible en:
<https://doi.org/10.1111/jdv.16623>
<https://onlinelibrary.wiley.com/doi/epdf/10.1111/jdv.16623>
31. Jakhar D, Kaur I, Kaul S. **Art of performing dermoscopy during the times of coronavirus disease (COVID-19): simple change in approach can save the day.** [Internet]. 2020 [citado 9 jun 2020];20:[aprox. 7 p.]. Disponible en: <https://doi.org/10.1111/jdv.16412>
<https://onlinelibrary.wiley.com/doi/epdf/10.1111/jdv.16412>
32. Kasperkiewicz M, Schmidt E, Fairley JA. **Expert recommendations for the management of autoimmune bullous diseases during the COVID-19 pandemic.** [Internet]. 2020 [citado 9 jun 2020];20:[aprox. 9 p.]. Disponible en: <https://doi.org/10.1111/jdv.16525>
<https://onlinelibrary.wiley.com/doi/epdf/10.1111/jdv.16525>

33. Kluger N, Scrivener Y, **First Published: The use of Google trends for acral symptoms during COVID-19 outbreak in France.** [Internet]. 2020 [citado 9 jun 2020];20:[aprox. 8 p.]. Disponible en:
<https://doi.org/10.1111/jdv.16572>
<https://onlinelibrary.wiley.com/doi/epdf/10.1111/jdv.16572>
34. Ling Y, Tay A. **COVID-19 and dermatology patients.** [Internet]. 2020 [citado 9 jun 2020];20:[aprox. 7 p.]. Disponible en: <https://dermnetnz.org/topics/COVID-19/>
35. Locatelli AG, Robustelli E, Vezzoli P. **Histologic features of long lasting chilblain-like lesions in a pediatric COVID-19 patient.** [Internet]. 2020 [citado 9 jun 2020];20:[aprox. 8 p.]. Disponible en:
<https://doi.org/10.1111/jdv.16617>
<https://onlinelibrary.wiley.com/doi/epdf/10.1111/jdv.16617>
36. Mahé E, Birckel S. **A distinctive skin rash associated with Coronavirus Disease 2019?** [Internet]. 2020 [citado 9 jun 2020];20:[aprox. 9 p.]. Disponible en:
<https://doi.org/10.1111/jdv.16471>
<https://onlinelibrary.wiley.com/doi/epdf/10.1111/jdv.16471>
37. Marasca C, Ruggiero A, Annunziata MC. **Face the COVID-19 emergency: measures applied in an Italian Dermatologic Clinic.** [Internet]. 2020 [citado 9 jun 2020];20:[aprox. 7 p.]. Disponible en:
<https://doi.org/10.1111/jdv.16476>
<https://onlinelibrary.wiley.com/doi/epdf/10.1111/jdv.16476>
38. Messina F, Piaserico S. **SARS-CoV-2 infection in a psoriatic patient treated with IL-23 inhibitor.** [Internet]. 2020 [citado 9 jun 2020];20:[aprox. 8 p.]. Disponible en:
<https://doi.org/10.1111/jdv.16468>
<https://onlinelibrary.wiley.com/doi/epdf/10.1111/jdv.16468>
39. Mugheddu C, Pizzatti L, Sanna S. **COVID-19 pulmonary infection in erythrodermic psoriatic patient with oligodendroglioma: safety and compatibility of apremilast with critical intensive care management.** [Internet]. 2020 [citado 9 jun 2020];20:[aprox. 9 p.]. Disponible en:
<https://doi.org/10.1111/jdv.16625>
<https://onlinelibrary.wiley.com/doi/epdf/10.1111/jdv.16625>
40. Papadavid E, Scaribrick J, Ortiz P. **Management of primary cutaneous lymphoma patients during COVID-19 pandemic: EORTC CLTF.** Guidelines Maarten Vermeer. [Internet]. 2020 [citado 9 jun 2020];20:[aprox. 8 p.]. Disponible en:
<https://doi.org/10.1111/jdv.16593>
<https://onlinelibrary.wiley.com/doi/epdf/10.1111/jdv.16593>

41. Pei S, Xue Y, Zhao S. **Occupational skin conditions on the frontline: A survey among 484 Chinese healthcare professionals caring for Covid-19 patients.** [Internet]. 2020 [citado 9 jun 2020];20:[aprox. 10 p.]. Disponible en: <https://doi.org/10.1111/jdv.16570>
<https://onlinelibrary.wiley.com/doi/epdf/10.1111/jdv.16570>
42. Piccolo V, Neri I, Filippeschi C. **Chilblain-like lesions during COVID-19 epidemic: a preliminary study on 63 patients.** [Internet]. 2020 [citado 9 jun 2020];20:[aprox. 9 p.]. Disponible en:
<https://doi.org/10.1111/jdv.16526>
<https://onlinelibrary.wiley.com/doi/epdf/10.1111/jdv.16526>
43. Quaglino P, Fava P, Brizio M. **Metastatic melanoma treatment with checkpoint inhibitors in the COVID-19 era: experience from an Italian Skin Cancer Unit.** [Internet]. 2020 [citado 9 jun 2020];20:[aprox. 10 p.]. Disponible en:
<https://doi.org/10.1111/jdv.16586>
<https://onlinelibrary.wiley.com/doi/epdf/10.1111/jdv.16586>
44. Radi G, Diotallevi F, Campanati A. **Global coronavirus pandemic (2019-nCoV): implication for an Italian medium size dermatological clinic of a II level hospital.** [Internet]. 2020 [citado 9 jun 2020];20:[aprox. 10 p.]. Disponible en:
<https://doi.org/10.1111/jdv.16386>
<https://onlinelibrary.wiley.com/doi/epdf/10.1111/jdv.16386>
45. Ramirez V, Efe D, Fischer M. **Drug-induced vasculitis in a patient with COVID-19.** [Internet]. 2020 [citado 9 jun 2020];20:[aprox. 9 p.]. Disponible en:
<https://doi.org/10.1111/jdv.16588>
<https://onlinelibrary.wiley.com/doi/epdf/10.1111/jdv.16588>
46. Ramondetta M, Panzone P. **Chilblain acral lesions in the COVID -19 era. Are they marker of infection in asymptomatic patients?** [Internet]. 2020 [citado 9 jun 2020];20:[aprox. 9 p.]. Disponible en:
<https://doi.org/10.1111/jdv.16636>
<https://onlinelibrary.wiley.com/doi/epdf/10.1111/jdv.16636>
47. Recalcati S, Barbagallo T, Frasin LA. **Acral cutaneous lesions in the time of COVID-19.** [Internet]. 2020 [citado 9 jun 2020];20:[aprox. 8 p.]. Disponible en:
<https://doi.org/10.1111/jdv.16533>
<https://onlinelibrary.wiley.com/doi/epdf/10.1111/jdv.16533>
48. Recalcati S. **Cutaneous manifestations in COVID-19: a first perspective.** J Eur Acad Dermatol Venereol. [Internet]. 2020 [citado 9 jun 2020];20:[aprox. 8 p.]. Disponible en:
<https://onlinelibrary.wiley.com/doi/epdf/10.1111/jdv.16387>

49. Reinholz M. **French First Published: Medical education and care in dermatology during the SARS-CoV2 pandemic: challenges and chances.** [Internet]. 2020 [citado 9 jun 2020];20:[aprox. 9 p.]. Disponible en:
<https://doi.org/10.1111/jdv.16391>
<https://onlinelibrary.wiley.com/doi/epdf/10.1111/jdv.16391>
50. Robustelli E, Vezzoli P, Carugno A. **Acute Generalized Exanthematous Pustulosis with Erythema Multiforme-Like lesions in a COVID-19 woman.** [Internet]. 2020 [citado 9 jun 2020];20:[aprox. 9 p.]. Disponible en: <https://doi.org/10.1111/jdv.16613>
<https://onlinelibrary.wiley.com/doi/epdf/10.1111/jdv.16613>
51. Rodríguez-Jiménez P, Chicharro P, De Argila D. **Reply to “Acute urticaria with pyrexia as the first manifestations of a COVID-19 infection”: Urticaria-like lesions in COVID-19 patients are not really urticaria. A case with clinicopathologic correlation.** [Internet]. 2020 [citado 9 jun 2020];20:[aprox. 9 p.]. Disponible en:
<https://doi.org/10.1111/jdv.16618>
<https://onlinelibrary.wiley.com/doi/epdf/10.1111/jdv.16618>
52. Sernicola A, Carnicelli G, Di Fraia M. **“Toxic erythema” and eosinophilia associated to tocilizumab therapy in a COVID-19 patient.** [Internet]. 2020 [citado 9 jun 2020];20:[aprox. 6 p.]. Disponible en: <https://doi.org/10.1111/jdv.16620>
<https://onlinelibrary.wiley.com/doi/epdf/10.1111/jdv.16620>
53. Singh M, Pawar M, Bothra A. **Personal protective equipment induced facial dermatoses in healthcare workers managing Coronavirus disease 2019.** [Internet]. 2020 [citado 9 jun 2020];20:[aprox. 7 p.]. Disponible en: <https://doi.org/10.1111/jdv.16628>
<https://onlinelibrary.wiley.com/doi/epdf/10.1111/jdv.16628>
54. Skayem C, Cassius C, Ben M. **Tele dermatology for COVID-19 cutaneous lesions: substitute or supplement?** [Internet]. 2020 [citado 9 jun 2020];20:[aprox. 5 p.]. Disponible en:
<https://doi.org/10.1111/jdv.16630>
<https://onlinelibrary.wiley.com/doi/epdf/10.1111/jdv.16630>
55. Skroza N, Bernardini N, Balduzzi V. **A late onset widespread skin rash in a previous Covid-19 infected patient: viral or multidrug effect?** [Internet]. 2020 [citado 9 jun 2020];20:[aprox. 9 p.]. Disponible en: <https://doi.org/10.1111/jdv.16633>
<https://onlinelibrary.wiley.com/doi/epdf/10.1111/jdv.16633>
56. Suarez-Valle D, Fernandez-Nieto B, Diaz-Guimaraens. **Acro-ischemia in hospitalized COVID-19 patients.** [Internet]. 2020 [citado 9 jun 2020];20:[aprox. 10 p.]. Disponible en:
<https://doi.org/10.1111/jdv.16592>
<https://onlinelibrary.wiley.com/doi/epdf/10.1111/jdv.16592>

57. Su CJ, Lee CH. **Viral exanthem in COVID-19, a clinical enigma with biological significance.** [Internet]. 2020 [citado 9 jun 2020];20:[aprox. 8 p.]. Disponible en: <https://doi.org/10.1111/jdv.16469>
<https://onlinelibrary.wiley.com/doi/epdf/10.1111/jdv.16469>
58. Tagliaferri L, Di Stefani A, Schinzari G. **Skin cancer triage and management during COVID-19 pandemic.** [Internet]. 2020 [citado 9 jun 2020];20:[aprox. 9 p.]. Disponible en: <https://doi.org/10.1111/jdv.16529>
<https://onlinelibrary.wiley.com/doi/epdf/10.1111/jdv.16529>
<https://onlinelibrary.wiley.com/doi/epdf/10.1111/jdv.16529>
59. Tammaro G, Adebajo F. **Cutaneous manifestations in COVID-19: the experiences of Barcelona and Rome.** [Internet]. 2020 [citado 9 jun 2020];20:[aprox. 9 p.]. Disponible en: <https://doi.org/10.1111/jdv.16530>
<https://onlinelibrary.wiley.com/doi/epdf/10.1111/jdv.16530>
60. van Damme C, Berlingin E, Saussez S. **Acute urticaria with pyrexia as the first manifestations of a COVID-19 infection.** [Internet]. 2020 [citado 9 jun 2020];20:[aprox. 10 p.]. Disponible en: <https://doi.org/10.1111/jdv.16523>
<https://onlinelibrary.wiley.com/doi/epdf/10.1111/jdv.16523>
61. Wollenberg A, Flohr C, Simon D, et al. **European Task Force on Atopic Dermatitis (ETFAD) statement on severe acute respiratory syndrome coronavirus 2 (SARS-Cov-2)-infection and atopic dermatitis.** [Internet]. 2020 [citado 9 jun 2020];20:[aprox. 8 p.]. Disponible en: <https://doi.org/10.1111/jdv.16411>
<https://onlinelibrary.wiley.com/doi/epdf/10.1111/jdv.16411>
62. Wollina U. **Challenges of COVID-19 pandemic for dermatology.** Dermatologic Therapy [Internet]. 2020 [citado 9 jun 2020];20:[aprox. 8 p.]. Disponible en: <https://onlinelibrary.wiley.com/doi/abs/10.1111/dth.13430>
63. Yan Y, Chen H, Chen L, et al. **Consensus of Chinese experts on protection of skin and mucous membrane barrier for healthcare workers fighting against coronavirus disease 2019.** Dermatologic Therapy. [Internet]. 2020 [citado 9 jun 2020];20:[aprox. 8 p.]. Disponible en: <https://onlinelibrary.wiley.com/doi/abs/10.1111/dth.13310>
64. Zengarini C, Orioni G, Cascavilla A. **Histological pattern in Covid-19 induced viral rash.** [Internet]. 2020 [citado 9 jun 2020];20:[aprox. 9 p.]. Disponible en: <https://doi.org/10.1111/jdv.16569>
<https://onlinelibrary.wiley.com/doi/epdf/10.1111/jdv.16569>
65. Zhang H, Tang K, Fang R. **What dermatologists could do to cope with the novel coronavirus (SARS-CoV-2): a dermatologist's perspective from China.** [Internet]. 2020

[citado 9 jun 2020];20:[aprox. 9 p.]. Disponible en: <https://doi.org/10.1111/jdv.16389>
<https://onlinelibrary.wiley.com/doi/epdf/10.1111/jdv.16389>

66. Zhang B, Zhai R, Ma L. **COVID-19 epidemic: Skin protection for health care workers must not be ignored.** [Internet]. 2020 [citado 9 jun 2020];20:[aprox. 7 p.]. Disponible en: <https://doi.org/10.1111/jdv.16573>
<https://onlinelibrary.wiley.com/doi/epdf/10.1111/jdv.16573>
67. Zheng Y, Lai W. **Dermatology staff participate in fight against Covid-19 in China.** J Eur Acad Dermatol Venereol. [Internet]. 2020 [citado 9 jun 2020];20:[aprox. 8 p.]. Disponible en: <https://doi.org/10.1111/jdv.16390>
<https://onlinelibrary.wiley.com/doi/abs/10.1111/jdv.16390>

BASES DE DATOS CONSULTADAS: PUBMED/MEDLINE, ONLINELIBRARY WILEY
Compilación: Dra.C. Maria del Carmen González Rivero

Noticias

1. **Cinco lesiones de la piel asociadas a la COVID-19. Técnicas para protegerse ...**[Leer más](#)
2. **Coronavirus: cinco lesiones de la piel asociadas a la COVID-19. El estudio 'Covid Piel' establece las manifestaciones cutáneas más frecuentes a causa del SARS-Cov-2.** Redacción Médica. [Leer más](#)
3. **COVID-toes,' tracking dermatological symptoms of COVID-19...** [Leer más](#)
4. **Dermatologic Changes With COVID-19: What We Know and Don't Know...** [Leer más](#)
5. **La COVID-19 ataca también a la piel: alertan de nuevos síntomas. Se trata de otra manifestación más de la enfermedad que está empezando a estudiar dermatólogos...**[Leer más](#)
6. **La COVID-19: erupciones u otras lesiones en la piel, la nueva enfermedad todavía no se ha demostrado científicamente...** [Leer más](#)
7. **Manifestaciones cutáneas de la COVID-19. Puede afectar diferentes sistemas de órganos, probablemente incluyendo la piel.** IntraMed... [Leer más](#)
8. **¿Quizás el papel de la COVID -19 es facilitar otras enfermedades víricas o reactivar una enfermedad vírica subyacente.** Infomed...[Leer más](#)

Compilación: Dra.C. Maria del Carmen González Rivero

Equipo [Bibliografía](#) y DSI de la Biblioteca Médica Nacional.
Dra.C. [Maria del Carmen González Rivero](#) / Lic. [Sonia Santana Arroyo](#)/
Dirección: Lic. [Yanet Lujardo Escobar](#)