

Manejo de la displasia arritmogénica ventricular derecha con TV/FV

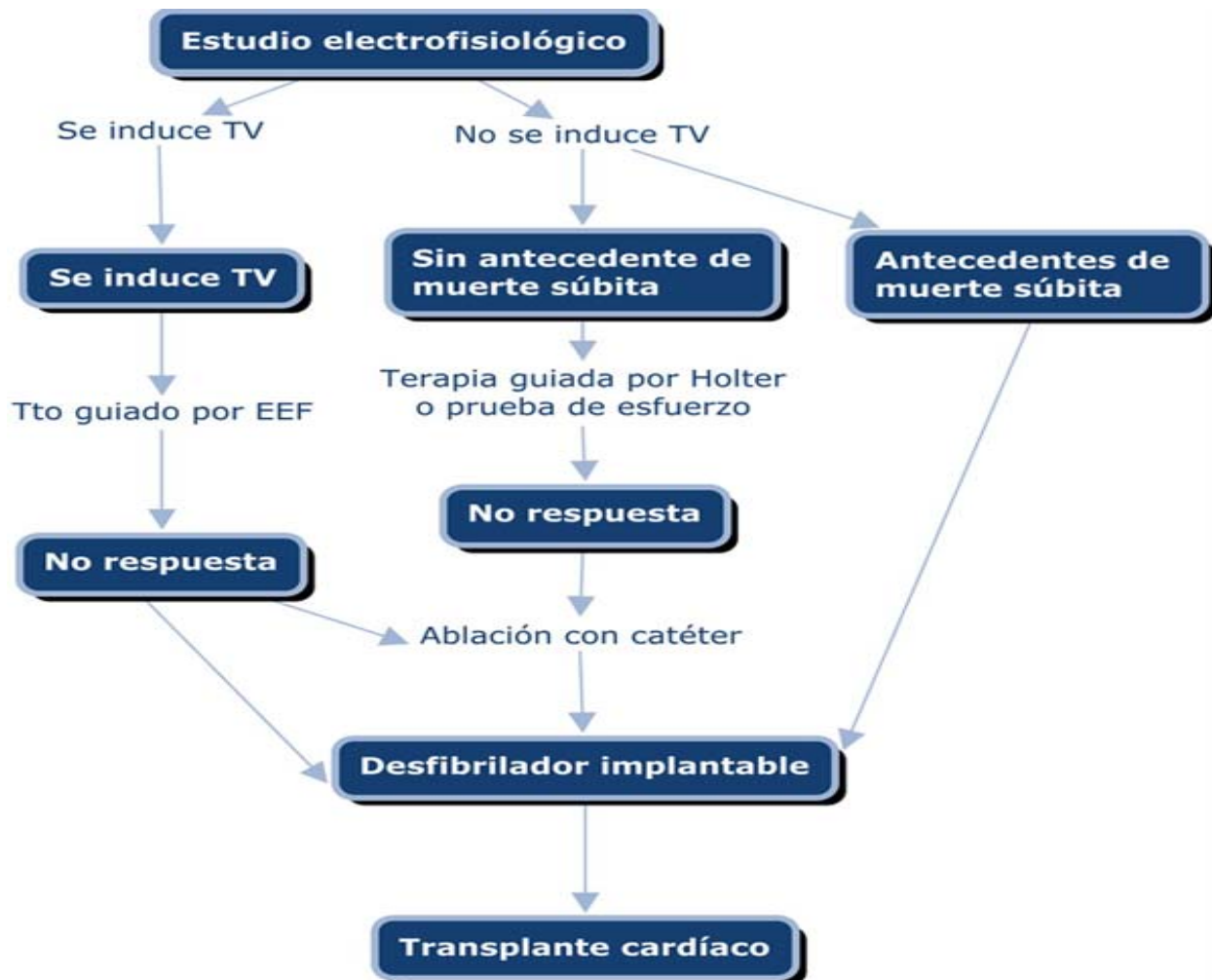

Corrado D et al. Arrhythmogenic right ventricular cardiomyopathy: diagnosis, prognosis and treatment. Heart 2000;83:588-95